

**SQUAMOUS ODONTOGENIC TUMOR LIKE PROLIFERATIONS IN
DENTIGEROUS CYST- A CHANCE FINDING.**

Dr. Aditi Dilip Vaidya

Post Graduate Student, Dept. of Oral and Maxillofacial Pathology D Y Patil University School of
Dentistry, Sector 7, Nerul, Navi Mumbai, Maharashtra, India, Pin-4000706

aditivaidya567@gmail.com

Dr. Treville Pereira (MDS)

Professor, Dept. of Oral and Maxillofacial Pathology D Y Patil University School of Dentistry,
Sector 7, Nerul, Navi Mumbai, Maharashtra, India, Pin-4000706

treville.pereira@dypatil.edu

Atharva Kate

Intern, D Y Patil University School of Dentistry, Sector 7, Nerul, Navi Mumbai, Maharashtra,
India, Pin-4000706

atharvakate244@gmail.com

Sakshi Mahadik

Intern, D Y Patil University School of Dentistry, Sector 7, Nerul, Navi Mumbai, Maharashtra,
India, Pin-4000706

mahadiksakshi2@gmail.com

ABSTRACT

A female patient, aged 47 years came to the hospital with a dental complaint. During the examination, presence of intraoral swelling distal to the lower right second molar. The patient provided verbal consent to remove the tooth, and subsequent histopathological examination confirmed a diagnosis of squamous odontogenic tumor-like proliferations in dentigerous cyst . This entity is rare and has benign behaviour. Typically they are solitary and unilocular. Herein, we report a classic case of squamous odontogenic tumor-like proliferations in walls of dentigerous cyst .

Keywords : squamous odontogenic tumor-like proliferations , squamous odontogenic tumor, dentigerous cyst.

INTRODUCTION

The Squamous odontogenic tumor (SOT) is an infrequent, benign, locally invasive odontogenic neoplasm of epithelial origin which comprises variably sized islands of well-differentiated squamous epithelium supported in a fibrous stroma. The suggested determinants of SOTs include epithelial rests of Malassez, gingival surface epithelium, and remnants of the dental lamina.¹²

It is a slow growing lesion with tooth mobility, swelling of alveolar process and slight pain are possible indicators of the underlying lesion. Radiography of the central variant of SOT shows triangular unilocular radiolucency involving roots of adjacent teeth. Whereas, 'saucerization' of underlying bone is a sequel of a rare peripheral variant of SOT.³ Till date, approximately 110 of SOTs have been reported in literature.⁴ In contrast to odontogenic tumors, rarely SOTs have been associated with impacted teeth. SOT like islands or SOT-like proliferations (SOT-LP) in walls of cysts is regarded as reactive hyperplasia of the cystic epithelium³. This article presents a case of SOT-LP in the walls of dentigerous cyst.

CASE PRESENTATION

A 47-year- old female reported to our institute with a chief complaint of pain and swelling in the lower right back region of the jaw since 1 month. Patient gave a positive medical history of hypertension and was under medications for the same. On intraoral examination presence of intraoral swelling distal to 47. (Fig 1) A panoramic radiograph revealed a well defined pericoronal radiolucency involving horizontally impacted tooth 48. (Fig 2) Based on clinical and radiographic findings a provisional diagnosis of a dentigerous cyst was made. The patient's consent was obtained to excise the lesion. Routine investigations were normal, and an excisional biopsy was performed under local anaesthesia.

Gross examination of the biopsy specimen showed a soft tissue bit measuring 2.5x2 cm in size, grayish white in color and firm in consistency.

On routine microscopic examination, hematoxylin and eosin stained soft tissue showed cystic epithelium resembling reduced enamel epithelium with areas of proliferation. Connective tissue capsule demonstrated presence of variable sized and shaped islands composed of benign squamous epithelial cells with occasional areas of vacuolization, keratinization and microcyst formation. Based on these characteristic histopathological findings, a confirmatory diagnosis of a dentigerous cyst with SOT-LP was made. (Fig 3,4)



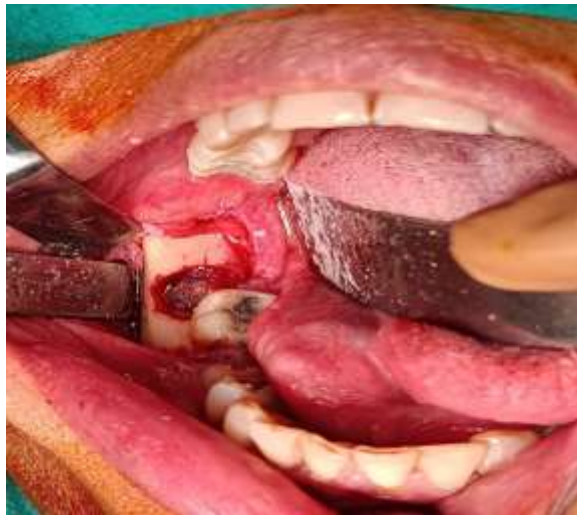

Fig 1: intraoral swelling distal to 47.



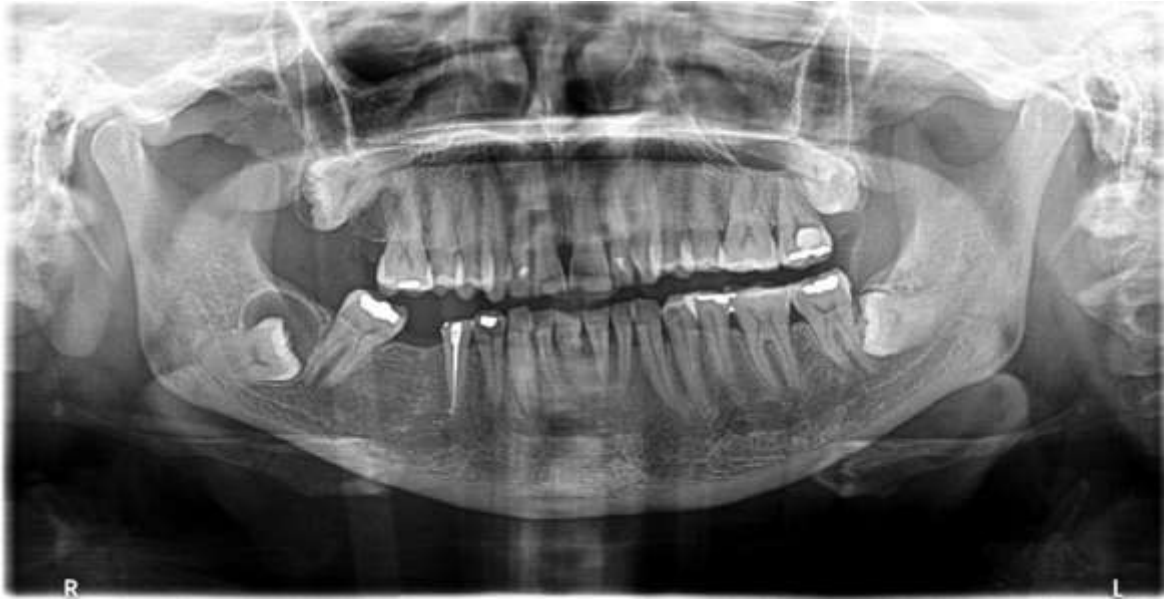

Fig 2: OPG demonstrating well defined pericoronal radiolucency involving horizontally impacted tooth 48.

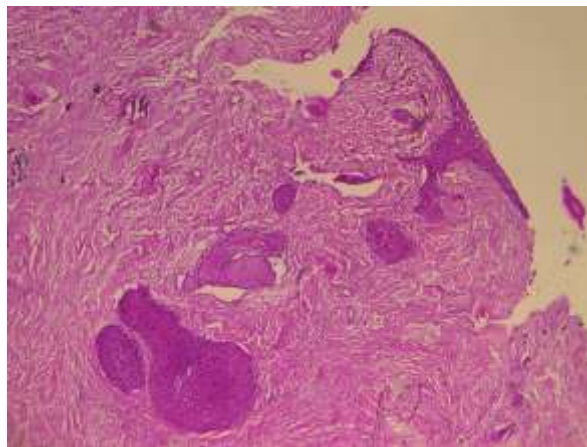

Fig 3: Hematoxylin and eosin stained soft tissue showing cystic epithelium resembling reduced enamel epithelium with areas of proliferation under 10x magnification.

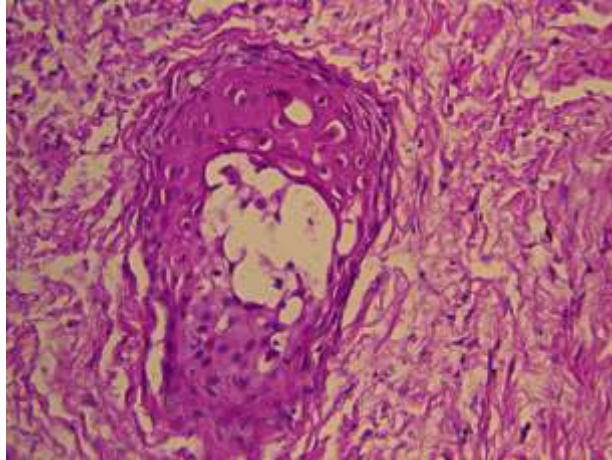

Fig 4: Hematoxylin and eosin stained soft tissue showing solitary island with benign squamous epithelial cells with occasional areas of vacuolization, keratinization and microcyst formation under 40x magnification.

DISCUSSION

WHO in 2005 categorized Squamous Odontogenic Tumor (SOT) as a benign odontogenic tumor of epithelial origin. Central variant is more common in contrast to the rare peripheral variant. Origin of SOT is debatable, some believe that it originates from remnants of dental lamina, gingival epithelium. Majority of researchers have theorized that epithelial rests of malassez in the periodontal ligament contribute to the origin due to occurrence of triangular radiolucency on the lateral surface of roots. Its histologic alike counterpart is designated as squamous odontogenic tumor (SOT) like proliferations, in which these proliferations are isolated in walls of odontogenic cysts.⁵ The pericoronal follicle of impacted is another potential site of genesis for these

proliferations.⁵ This possible origin supports our case as it has also been identified at pericoronal site. SOT and SOT-LP exhibit significant histological similarity, characterized by clusters of well-differentiated, non-keratinized squamous odontogenic epithelial cells encircled by fibrous connective tissue. In our case the histological study of the lesion revealed the presence of variable sized and shaped islands isolated in the cystic wall, comprising of proliferating squamous odontogenic cells, and no signs of cellular atypia. Wright et al⁶ in 1979 first reported five cases of SOT-LP in the walls of odontogenic cysts. There are documented cases of SOT-LP in walls of different cysts namely dentigerous cyst, radicular cyst, residual cyst, odontogenic keratocyst and glandular odontogenic cyst. To date, there have been no reports of recurrences or malignant alterations in the literature involving odontogenic cysts and SOT-LP. Nonetheless, periodic clinical and radiological examinations are required to identify potential neoplastic alterations and lesion recurrences.

Till date, 60 cases of SOT-LP have been reported, with the majority of cases in walls of radicular cysts (n=51), only seven cases involved a dentigerous cyst.^{7 8 9 10 4} A summary of clinico-histopathological features of SOT-LP arising from dentigerous cysts is shown in Table 1.

AUTHOR	AGE (In years)	SEX	SITE	INVOLVED TOOTH	BONE EXPANSION	HISTOLOGICAL FEATURES	DIAGNOSIS
Wright et al ⁶	45	Female	Mandible	47	No	Cyst composed of flattened stratified squamous epithelium of variable thickness. Cystic capsule demonstrated mural proliferations in the form of islands of variable size and morphology with squamous differentiation with no instance of peripheral palisading. Few islands showed microcystic degeneration. Few areas of the capsule were densely infiltrated by mixed inflammatory cells.	Squamous odontogenic tumor and dentigerous cyst, chronically inflamed.
Wright et al ⁶	53	Male	Mandible	48	No	Cyst composed of stratified squamous epithelial lining. Cystic capsule was minimally inflamed and demonstrated islands of squamous odontogenic epithelium without peripheral palisading. A few of the islands were associated with cholesterol granuloma.	Dentigerous cyst with mural epithelial proliferation.
Wright et al ⁶	36	Male	Mandible	48	No	Cystic lesion lined with stratified	Dentigerous cyst with mural

						squamous epithelium. The connective tissue wall showed a focal thickening containing irregular islands of squamous epithelium without peripheral palisading. A few of the islands showed cystic degeneration.	squamous odontogenic tumor.
Wright et al ⁶	65	Female	Mandible	38	No	Cyst composed of fragments of edematous stratified squamous epithelium on the luminal surface. A focus of large, irregular islands of squamous epithelium were noted within the cystic capsule. No peripheral palisading was evident. Capsule was focally infiltrated by dense collections of chronic inflammatory cells.	Dentigerous cyst, chronically inflamed. (Because of the small quantity of epithelial proliferation.)
Fay et al ¹¹	60	Male	Mandible	37	Unknown	Unknown	
Leventon et al ¹²	17	Female	Unknown	Unknown	No	Prominent islands of keratinizing squamous epithelium in the capsule of nonkeratinizing dentigerous cyst.	Dentigerous cyst with islands of keratinizing squamous epithelium.
Barbeiro et al ¹³	42	Male	Maxilla	18	No	Cystic lesion lined by nonkeratinized,	Dentigerous cyst showing SOT-LP

						stratified squamous epithelium, containing several islands of benign-appearing squamous epithelium in the cystic capsule	features.
Our case	47	Female	Mandible	48	No	Cystic lesion lined by nonkeratinized, stratified squamous epithelium. Cystic capsule shows presence of variably sized islands of benign squamous epithelial cells with occasional keratinization, areas of vacuolization and microcyst formation. No cellular atypia was noted.	Dentigerous cyst with SOT-LP.

Table 1. Review of reported cases of SOT-LP.

CONCLUSION

In light of the aforementioned, we believe it is imperative to perform a comprehensive histological analysis of every lesion extracted from the oral tissues. It is critical to avoid misdiagnosing SOT or other disorders such ameloblastoma or primary intrabony squamous cell carcinoma when a SOT-LP is present.

CONFLICT OF INTEREST

The authors declare NO conflicts of interests

REFERENCES

1. Badni M, Nagaraja A, Kamath V. Squamous odontogenic tumor: A case report and review of literature. *J Oral Maxillofac Pathol*. 2012 Jan;16(1):113–7.
2. Pullon PA, Shafer WG, Elzay RP, Kerr DA, Corio RL. Squamous odontogenic tumor. Report of six cases of a previously undescribed lesion. *Oral Surg Oral Med Oral Pathol*. 1975 Nov;40(5):616–30.
3. Philipsen HP, Reichart PA. Squamous odontogenic tumor (SOT): a benign neoplasm of the periodontium. A review of 36 reported cases. *J Clin Periodontol*. 1996 Oct;23(10):922–6.
4. Website [Internet]. Available from: Barbeiro CO, Barbeiro RH, Silveira HA, Almeida LY, León JE, Bufalino A. Maxillary dentigerous cyst showing squamous odontogenic tumor-like proliferation: surgical approach and literature review. *Autops Case Rep* [Internet]. 2021;11:e2021302. <https://doi.org/10.4322/acr.2021.302>
5. Cillo JE Jr, Ellis E 3rd, Kessler HP. Pericoronal squamous odontogenic tumor associated with an impacted mandibular third molar: a case report. *J Oral Maxillofac Surg*. 2005 Mar;63(3):413–6.
6. Wright JM Jr. Squamous odontogenic tumorlike proliferations in odontogenic cysts. *Oral Surg Oral Med Oral Pathol*. 1979 Apr;47(4):354–8.
7. Chrcanovic BR, Gomez RS. Squamous odontogenic tumor and squamous odontogenic

tumor-like proliferations in odontogenic cysts: An updated analysis of 170 cases reported in the literature. *J Craniomaxillofac Surg*. 2018 Mar;46(3):504–10.

8. Simon JH, Jensen JL. Squamous odontogenic tumor-like proliferations in periapical cysts. *J Endod*. 1985 Oct;11(10):446–8.
9. Laungani N, Hengen S, Nester C, Smith MH. Pericoronal radiolucency surrounding an impacted mandibular molar. *Oral Surg Oral Med Oral Pathol Oral Radiol*. 2020 Apr;129(4):286–9.
10. Unal T, Gomel M, Gunel O. Squamous odontogenic tumor-like islands in a radicular cyst: report of a case. *J Oral Maxillofac Surg*. 1987 Apr;45(4):346–9.
11. Fay JT, Banner J, Rothhouse L, Kolas S, Klinger BJ, Sayers RJ. Squamous odontogenic tumors arising in odontogenic cysts. *J Oral Med*. 1981 Apr-Jun;36(2):35–8.
12. Leventon GS, Happonen RP, Newland JR. Squamous odontogenic tumor. *Am J Surg Pathol*. 1981 Oct;5(7):671–7.
13. de Oliveira Barbeiro C, Barbeiro RH, da Silveira HA, de Almeida LY, León JE, Bufalino A. Maxillary dentigerous cyst showing squamous odontogenic tumor-like proliferation: surgical approach and literature review. *Maxillary dentigerous cyst showing squamous odontogenic tumor-like proliferation: surgical approach and literature review*. 2021 Jul 8;11:0–0.